ELBOWS

ELBOWS



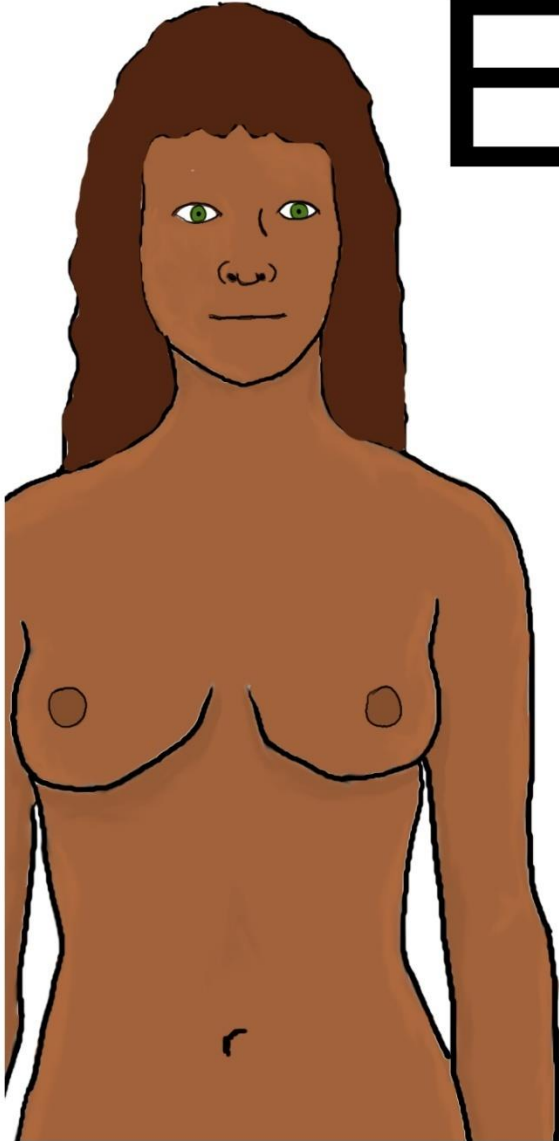

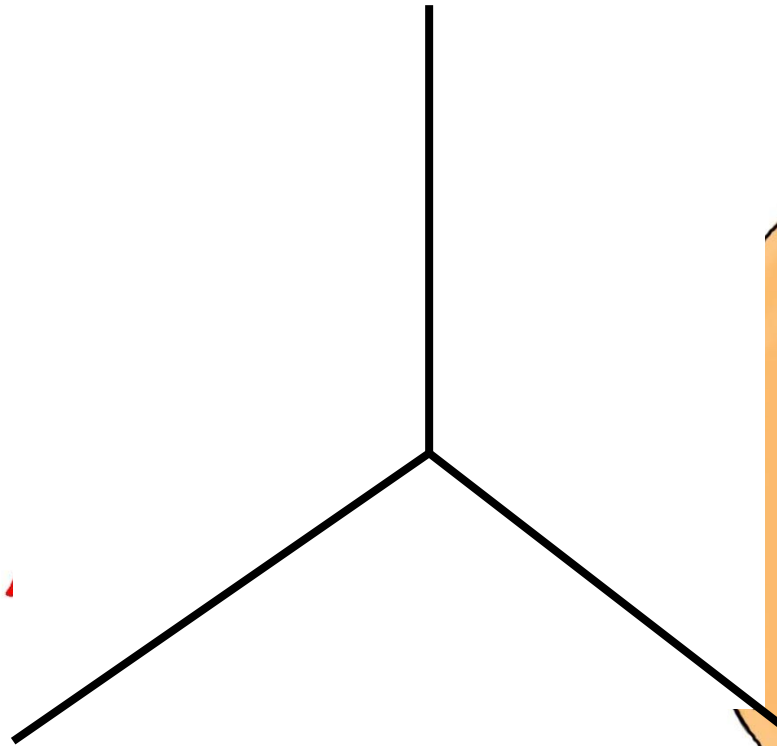

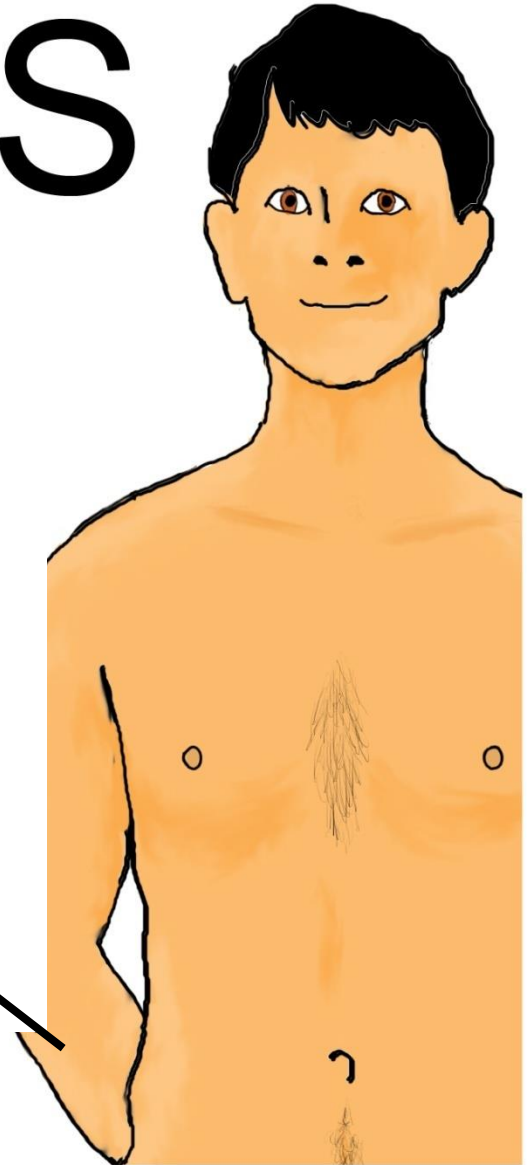

NAVEL



NAVEL



PUBIC HAIR



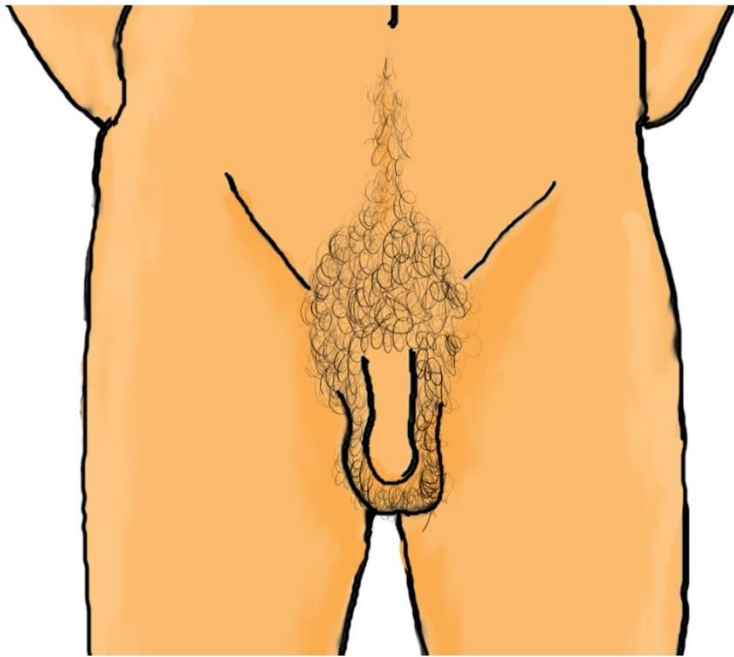

PUBIC HAIR



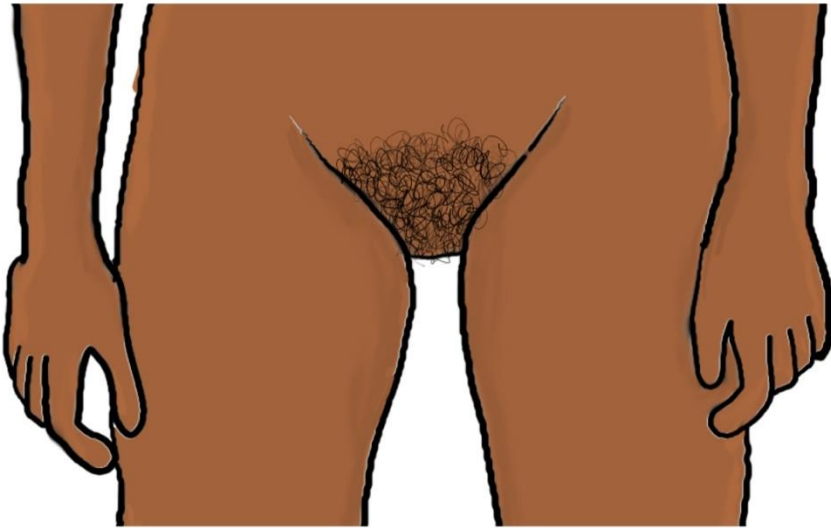

NIPPLES



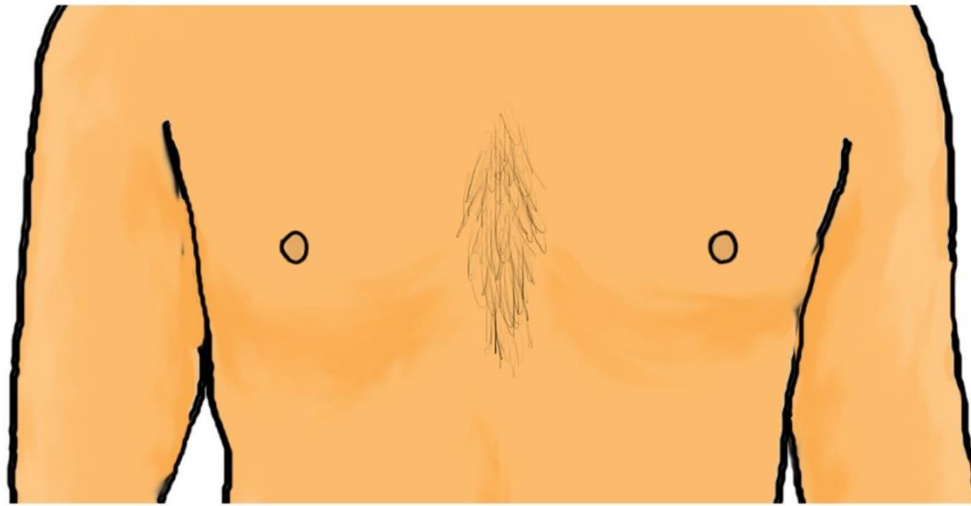

NIPPLES



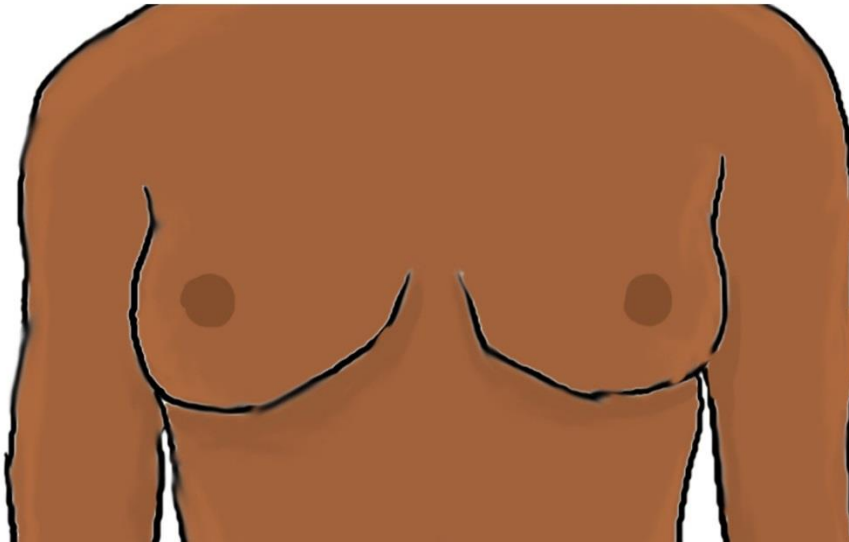

OVARIES



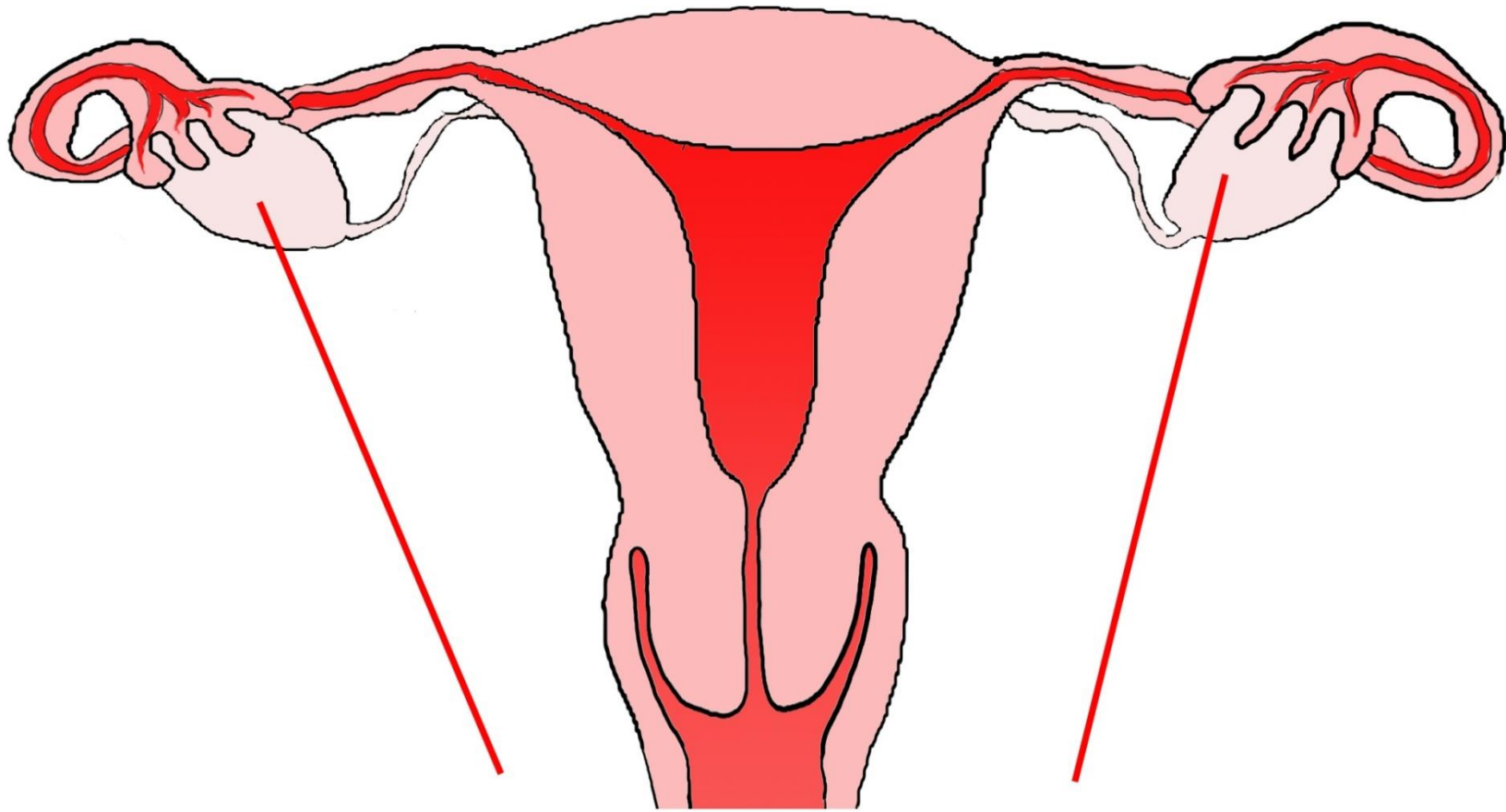

OVARIES

PENIS

PENIS



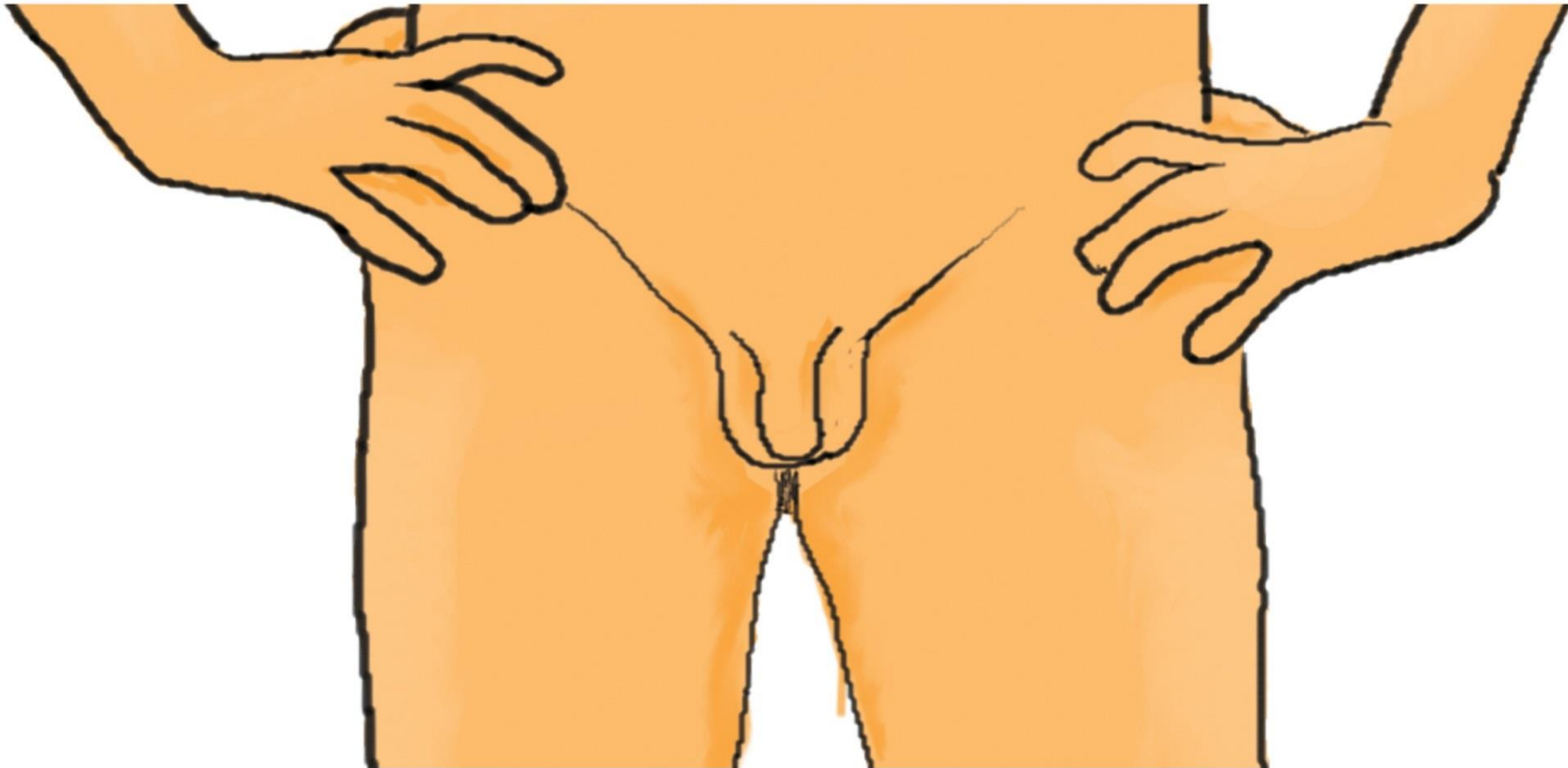

SCROTUM

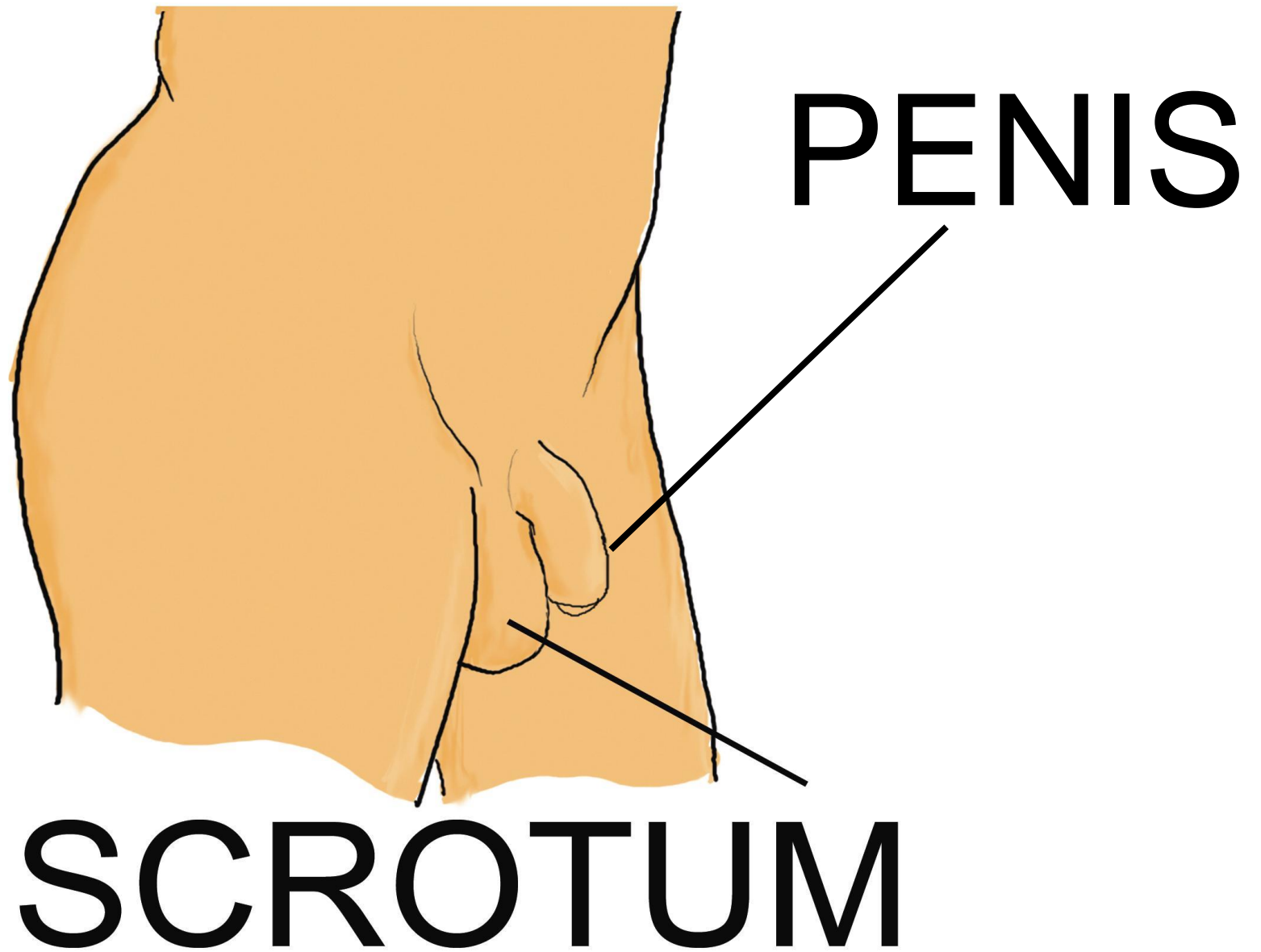

UTERUS



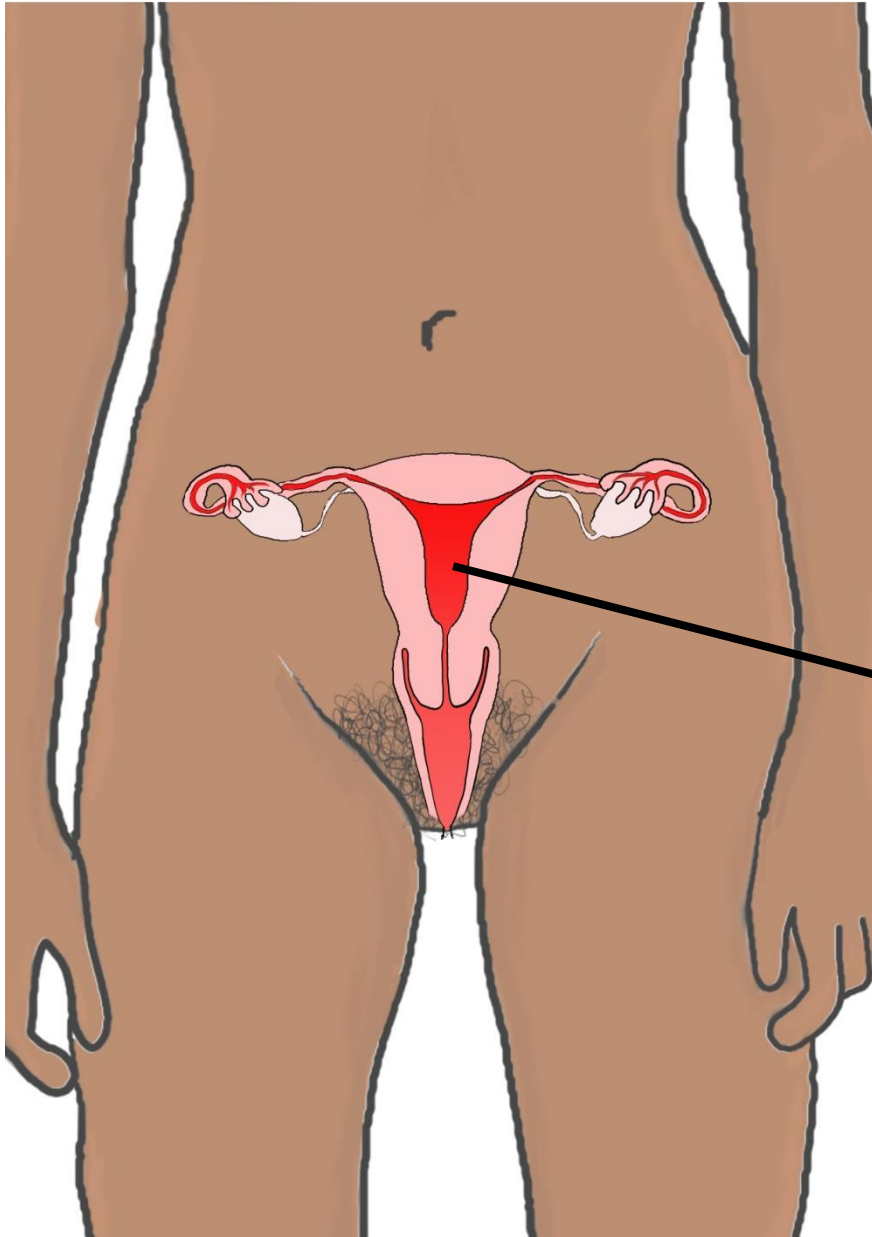

UTERUS

TESTICLES



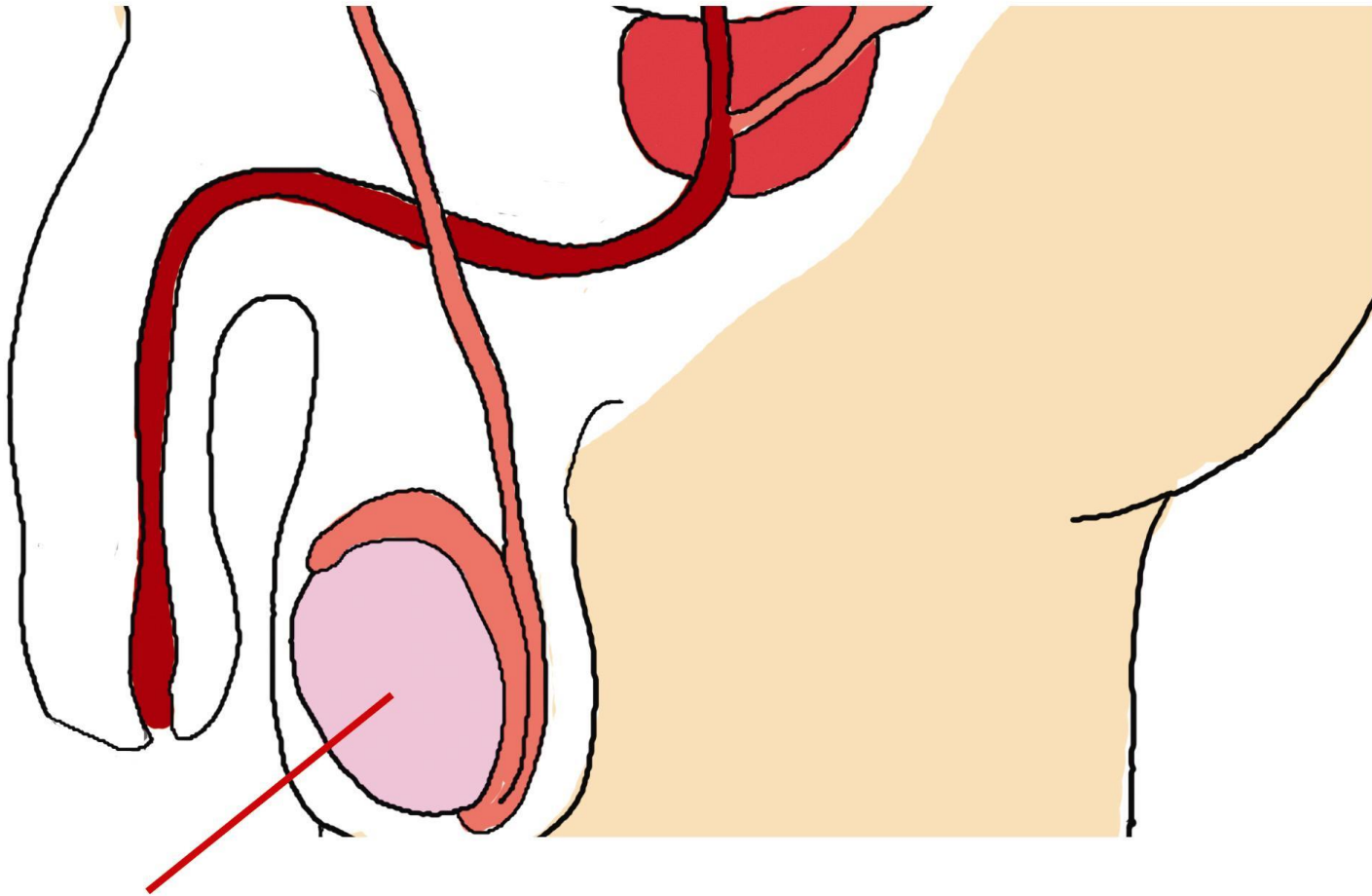

TESTICLES

VAGINA

VAGINA



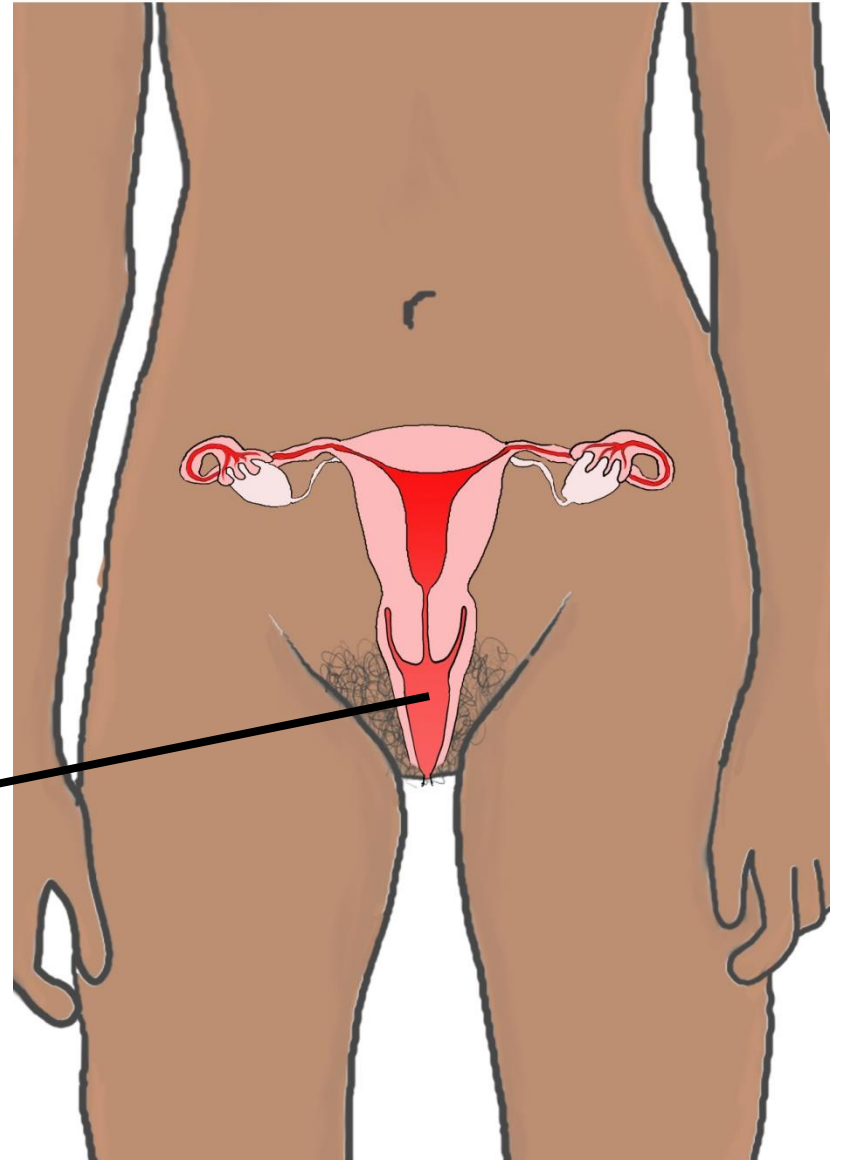

CLITORIS
VULVA



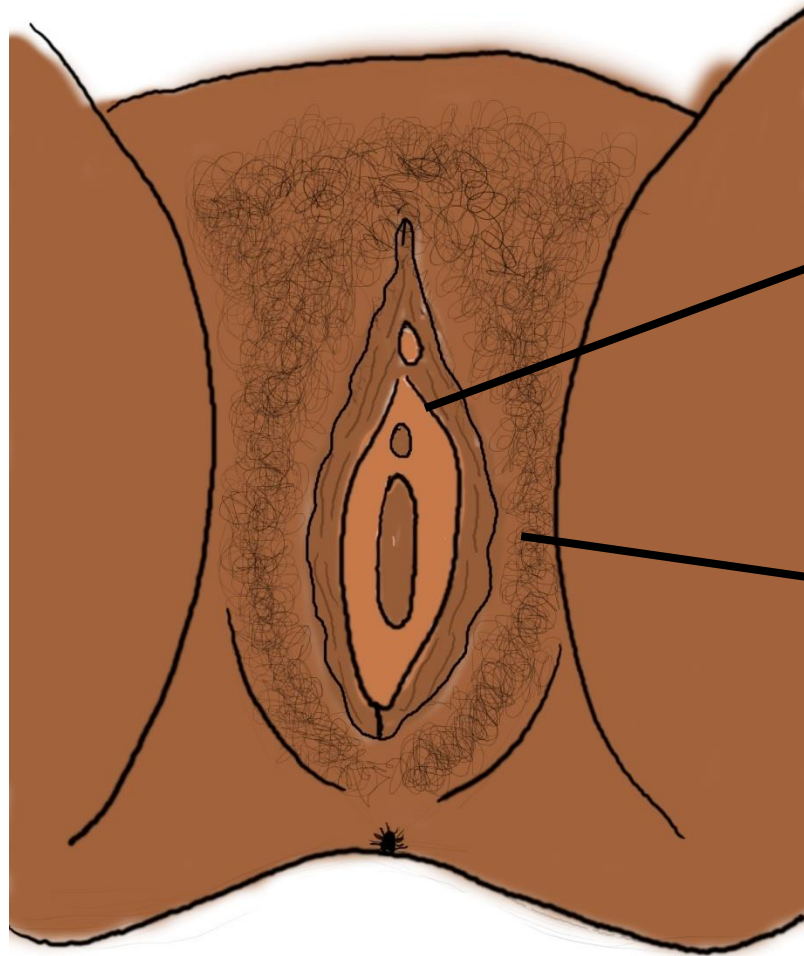

CLITORIS

VULVA

The external genitals of the female are collectively known as the **vulva**.
The term *vagina* is often used to refer to the female genitals, even though the vagina is internal.